



Aged donkey with worn teeth



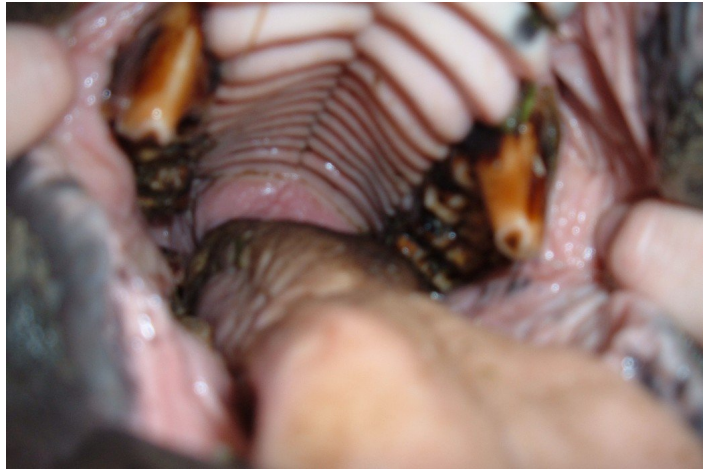

Above: Huge overgrown tusks



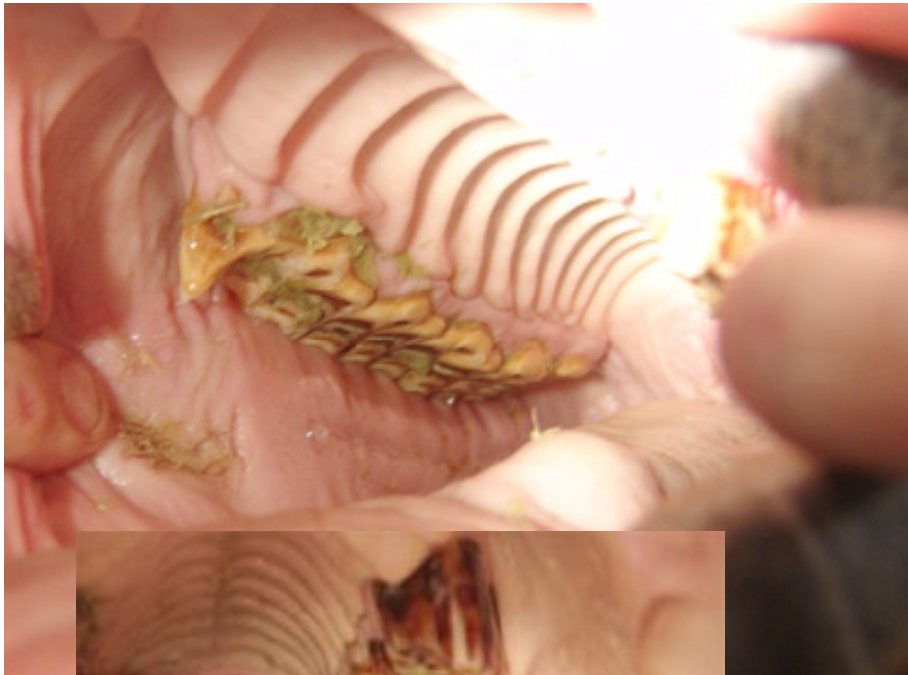

Left: Sharp hook which will puncture the opposite gum



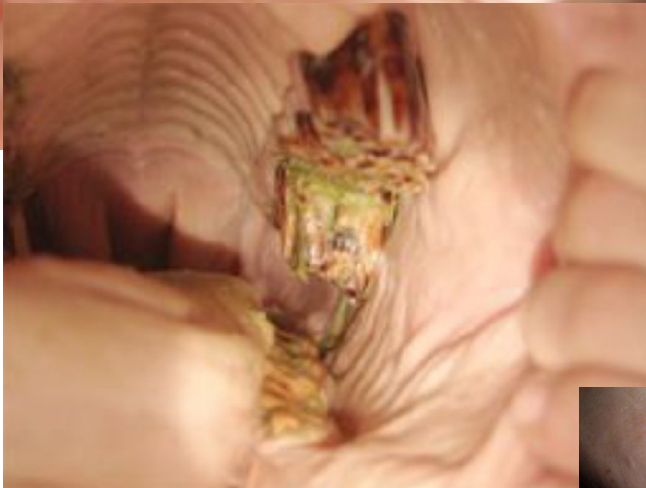

Left: Tooth protrusion half way along the upper jaw

Right: Donkey with a broken jaw (old injury)

